

Beaumont Health

Beaumont Health Scholarly Works and Archives

Conference Presentation Abstracts

Diagnostic Radiology and Molecular Imaging

9-29-2022

Intraorbital Transvenous Embolization of a Direct Arteriovenous Fistula

Olivia Cheng

Stella Chung
Beaumont Health

Jeffrey Wilseck
Beaumont Health

Alon Kahana
Beaumont Health

Follow this and additional works at: https://scholarlyworks.beaumont.org/radiology_confabstract



Part of the [Radiology Commons](#)

Recommended Citation

Cheng O, Chung S, Wilseck J, Kahana A. Intraorbital transvenous embolization of a direct arteriovenous fistula. Presented at: American Society of Ophthalmic Plastic and Reconstructive Surgery 53rd Annual Fall Scientific Symposium; 2022 Sep 29-30; Chicago, IL.

This Multimedia is brought to you for free and open access by the Diagnostic Radiology and Molecular Imaging at Beaumont Health Scholarly Works and Archives. It has been accepted for inclusion in Conference Presentation Abstracts by an authorized administrator of Beaumont Health Scholarly Works and Archives. For more information, please contact janet.zimmerman@beaumont.org.



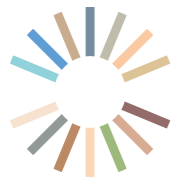

ORBITAL DISEASE

Intraorbital Transvenous Embolization of a Direct Arteriovenous Fistula

Olivia Cheng¹, Stella Chung^{1,2,3}, Jeffrey Wilseck⁴, Alon Kahana^{1,2,3}

¹Ophthalmology, William Beaumont Hospital, Royal Oak, Michigan, United States, ²Ophthalmology, Oakland University William Beaumont School of Medicine, Rochester, Michigan, United States, ³Kahana Oculoplastic & Orbital Surgery, Ann Arbor, Michigan, United States, ⁴Radiology, William Beaumont Hospital, Royal Oak, Michigan, United States

Management of Extreme Enophthalmos: Customized Techniques for Different Etiologies

Sasha Hubschman¹, Kelsey Roelofs¹, Pallavi Singh¹, Jeffrey Suh², Daniel Rootman¹, Robert Goldberg¹

¹Oculoplastic Department, Jules Stein Eye Institute, Los Angeles, California, United States, ²Department of Head and Neck Surgery, UCLA, Los Angeles, California, United States

Marginal Full Thickness Blepharotomy for Management of Orbital Compartment Syndrome

Stephen Dryden^{1,2}, George Salloum³, Andrew Meador¹, Jacquelyn Laplant², Aleksandr Kruglov², Brian Fowler², Matthew Wilson², James Fleming²

¹TN Oculoplastics, Nashville, Tennessee, United States, ²Ophthalmology, University of Tennessee Health Science Center, Hamilton Eye Institute, Memphis, Tennessee, United States, ³Eye Plastic and Reconstructive Surgeons of CNY, Syracuse, Tennessee, United States

Periocular Lymphangioma: 'Bleo'-Ing in the Wind

Akshay Gopinathan Nair^{1,2,3}, Bipasha Mukherjee⁴

¹Ophthalmic Plastic Surgery & Ocular Oncology Services, Advanced Eye Hospital and Institute, Navi Mumbai, India, ²Ophthalmic Plastic Surgery & Ocular Oncology Services, Aditya Jyot Eye Hospital, Mumbai, India, ³Ophthalmic Plastic Surgery and Ocular Oncology Services, R Jhunjhunwala Sankara Eye Hospital, Panvel, Navi Mumbai, India, ⁴Oculoplasty, Orbit, Trauma, Aesthetic and Reconstructive Surgery Services, Sankara Nethralaya, Chennai, India